Contents



Contents.....	iv
A Closer Look At... List of Discussions.....	ix
Body Fluid CAPsules Videos.....	x
Preface to First Edition.....	xii
Preface to Second Edition.....	xiii
Foreword to Second Edition.....	xiv
Contributors.....	xvi
Current and Past HCMC Members.....	xvii
Acknowledgments.....	xviii
How to Interpret Proficiency Testing Data and Use the Interactive Features.....	xix



Introduction and Technical Considerations.....	2
History of Cytology With Special Reference to the Development of Wright-Giemsa Staining.....	4
Technical Considerations.....	8
Cytocentrifuge Preparation.....	14
Cytocentrifuge Artifacts.....	16
Crystal Analysis with Polarizing Microscope and Color Compensator.....	20
Pap vs. Wright-Giemsa Stains.....	26
Multidisciplinary Approach to Body Fluids.....	34

David Blomberg, MD
Natalie Ellis, MD
Xiaoyin (Sara) Jiang, MD

Michael A. Linden, MD, PhD
Ifeyinwa Obiorah, MD, PhD
Etienne Mahe, MD, MSc



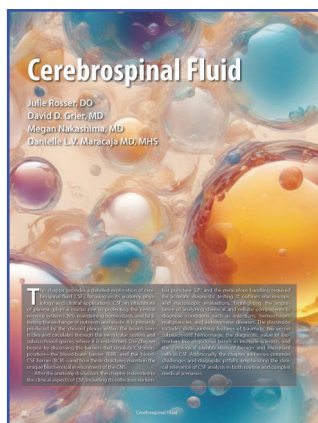

Cerebrospinal Fluid.....	48
Anatomy and Formation.....	50
Collection and Preparation.....	54
Laboratory Evaluation and Testing.....	57
<i>Multiple Sclerosis and Oligoclonal Bands.....</i>	<i>61</i>
Interpretation: Macroscopic Findings.....	64
<i>Traumatic Tap vs. Subarachnoid Hemorrhage.....</i>	<i>66</i>
<i>Traumatic Birth.....</i>	<i>70</i>
Interpretation: Microscopic Findings.....	72
Benign Hematopoietic Cells in CSF.....	73
Benign Non-Hematopoietic Cells in CSF.....	82
Malignant Cells in CSF.....	84
<i>B-Lymphoblastic Leukemia/Lymphoma (B-ALL).....</i>	<i>88</i>

Julie A. Rosser, DO
David Grier, MD
Megan Nakashima, MD
Danielle Maracaja, MD



Eric F. Glassy, MD

Pleural, Peritoneal, and Pericardial Fluids	90
Development of Serous Cavities and Mesothelial Cells	92
Fluid Dynamics in Serous Cavities	94
<i>Pleural Effusion Mechanisms</i>	96
Collection and Processing of Serous Fluids	98
Pleural Fluid.....	98
Peritoneal Fluid	100
Pericardial Fluid.....	102
Interpretation: Macroscopic Findings	104
Interpretation: Microscopic Findings.....	106
Interpretation: Laboratory Findings.....	108
<i>Classification and Evaluation of Serous Effusions:</i>	
<i>Transudates vs. Exudates</i>	110
<i>Diagnostic Peritoneal Lavage</i>	112
<i>Continuous Ambulatory Peritoneal Dialysis</i>	114



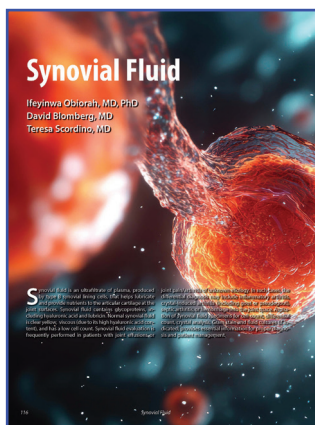

Ifeyinwa Obiorah, MD, PhD
David Blomberg, MD
Teresa Scordino, MD

Synovial Fluid	116
Anatomy and Composition.....	118
Collection	121
Interpretation: Macroscopic and Microscopic Findings.....	122
Synovial Fluid Crystals.....	126
<i>Eosinophilic Synovitis</i>	128



Natasha M. Savage, MD

Erythrocytes	130
Erythrocyte, Mature.....	132
Erythrocyte, Nucleated	136



Natasha M. Savage, MD

Granulocytes 140

Basophil, Mast Cell, Normal or Abnormal..... 142

Eosinophil, Any Stage 146

Neutrophil, Immature (Metamyelocyte, Myelocyte, or Promyelocyte) 150

CML in Body Fluids 153

Neutrophil, Segmented or Band..... 154



Kathryn Rizzo, DO

Lymphocytes and Plasma Cells 162

Lymphocyte 164

Lymphocyte, Reactive..... 172

How Reactive Lymphocytes Form 174

Lymphoma Cell 176

The Morphologic Spectrum of Lymphoma Cells
in Body Fluid Specimens..... 180

Plasma Cell Normal, Abnormal..... 186

Myelomatous Pleural Effusion 192



Megan Nakashima, MD

Mononuclear-Phagocytic Cells..... 194

Monocyte/Macrophage 196

Monocytes, Macrophages, and Mesothelial Cells 202

Macrophage Containing Erythrocyte(s) (Erythrophage)..... 204

Macrophage Containing Abundant Uniform Small
Lipid Vacuoles/Droplets (Lipophage)..... 208

Macrophage Containing Neutrophil(s) (Neutrophage)..... 212

Reiter Cells in Synovial Fluid 215

Macrophage Containing Hemosiderin (Siderophage) 216

Neutrophil/Macrophage Containing Crystal..... 220

Inclusions in Macrophages..... 222



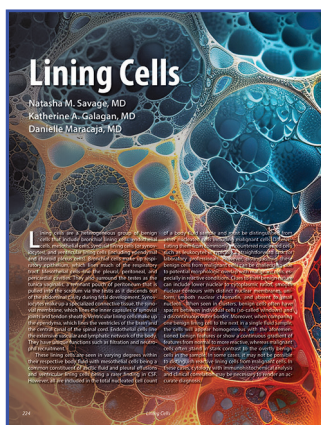

Natasha M. Savage, MD
Katherine A. Galagan, MD
Danielle Maracaja, MD



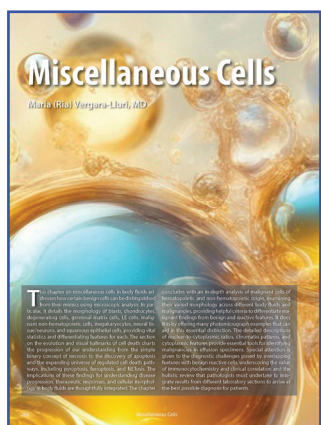

Maria (Ria) Vergara-Lluri, MD



Ifeyinwa Obiorah, MD, PhD
David Blomberg, MD

Lining Cells	224
Bronchial Lining Cell	226
<i>Ciliocytophthoria</i>	228
<i>Bronchoalveolar Lavage</i>	230
Endothelial Cell/Capillary	236
Mesothelial Cell	238
<i>Life Cycle of Mesothelial Cells</i>	246
Synoviocyte (Synovial Lining Cell)	256
Ventricular Lining Cell (Ependymal Cell or Choroid Plexus Cell)	258
<i>CSF Lining Cells</i>	260
<i>Choroid Plexus Papilloma</i>	264

Miscellaneous Cells	266
Blast Cell	268
Chondrocyte (Cartilage Cell)	274
Degenerating Cell	276
<i>Evolution and Visual Hallmarks of Cell Death</i>	280
Germinal Matrix Cell	286
LE (Lupus Erythematosus) Cell	288
Malignant Cell (Non-Hematopoietic)	292
<i>Criteria for Identification of Malignant Cells in Wright-Stained Cytocentrifuge Preparations</i>	301
<i>Hunting for Malignancy—Beyond the Wright-Stained Preparations</i>	346
Neural Tissue/Neuron	360
<i>Brain Tissue in CSF</i>	362
Megakaryocyte	364
Squamous Epithelial Cell	366

Crystals	370
Calcium Pyrophosphate Dihydrate (CPPD) Crystal	372
Cholesterol Crystal	376
<i>Chylous vs. Pseudochylous Effusions</i>	380
Hematin/Hematoidin Crystal	382
<i>Ingestion and Digestion of RBCs</i>	385
Monosodium Urate (MSU) Crystal	390
Crystal, NOS	394
<i>Needle-Shaped Crystals</i>	396
<i>Crystal-Induced Synovitis</i>	398



Katherine A. Galagan, MD
Teresa Scordino, MD



Katherine A. Galagan, MD
Maria (Ria) Vergara-Lluri, MD



David Blomberg, MD
Eric F. Glassy, MD

Microorganisms	402
Bacteria, Extracellular.....	404
<i>Extracellular Bacteria and Stain Precipitate</i>	407
Neutrophil/Macrophage Containing Bacteria.....	408
<i>Anaplasma/Ehrlichia</i>	412
<i>Anaplasma/Ehrlichia and Tick-Borne Diseases</i>	415
Parasite.....	420
<i>CNS Amoebiasis</i>	422
<i>Neurosyphilis</i>	426
Yeast/Fungi, Extracellular.....	428
<i>Cryptococcal Meningitis</i>	434
<i>Pneumocystis jirovecii</i>	436
<i>Pneumocystis in Bronchoalveolar Lavage (BAL) Specimens</i>	438
Neutrophil/Macrophage Containing Fungi.....	442
<i>Special Stains to Identify Intracellular Organisms</i>	446

Miscellaneous Findings	448
Fat Droplets or Globules, Free.....	450
Mitotic Figure.....	452
Stain Precipitate.....	456
<i>Challenges of Differentiating Stain Precipitate from Bacteria and Degenerating Cells</i>	459
Starch Granule.....	466

Appendix	468
Proficiency Testing Best Practices.....	470
Proficiency Testing in Hematology and Body Fluids.....	471
Overview of Hematology and Clinical Microscopy Committee Activities.....	476
Body Fluid Master List.....	477
The Road to DigitalScope®.....	478
Viewing Virtual Body Fluid Smears.....	480
Virtual Body Fluids PT Program.....	482
Selected References.....	509
Index.....	520
Colophon.....	542